

Ulnar stabilisation

Post-Sauve Kapandji
Pronator quadratus



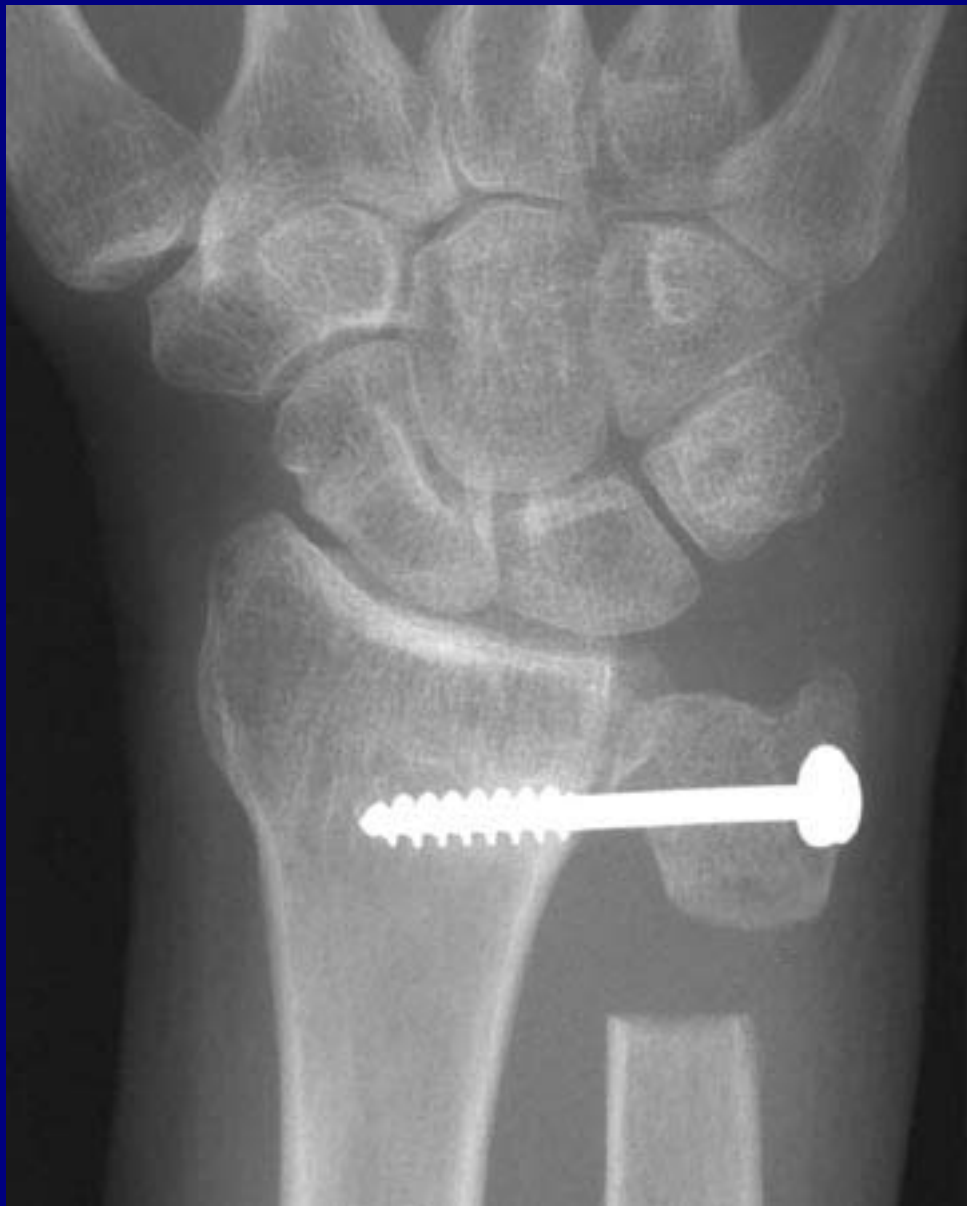

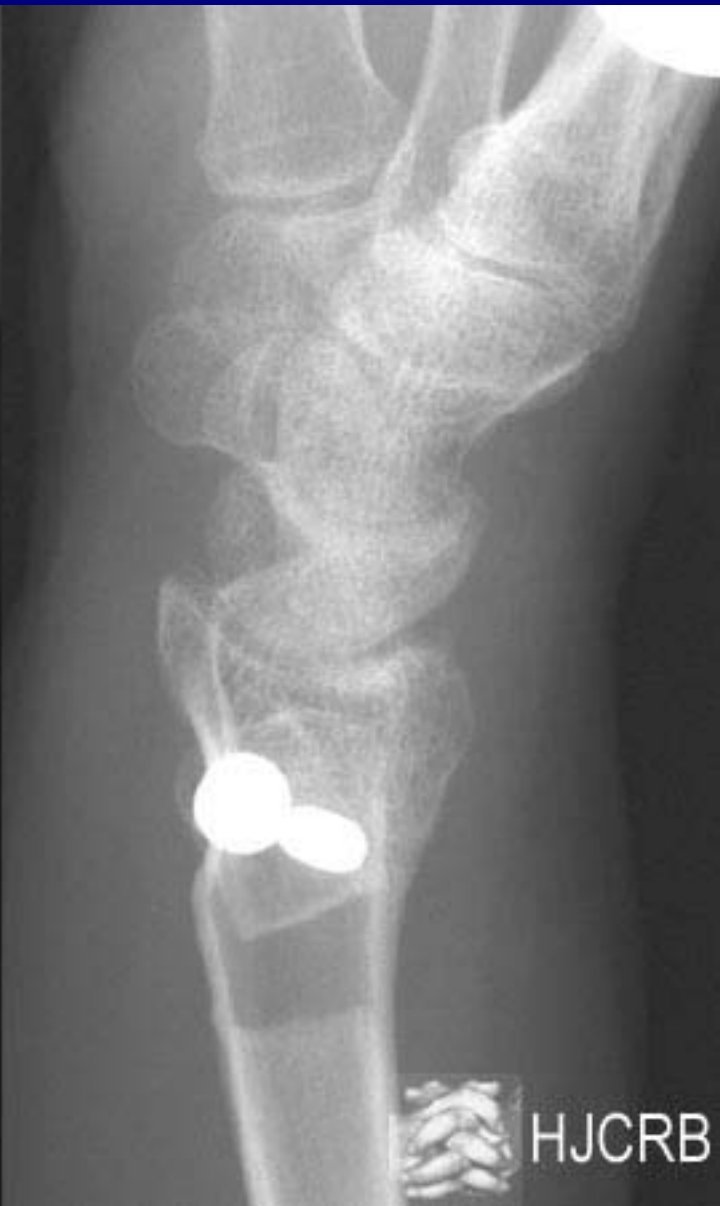

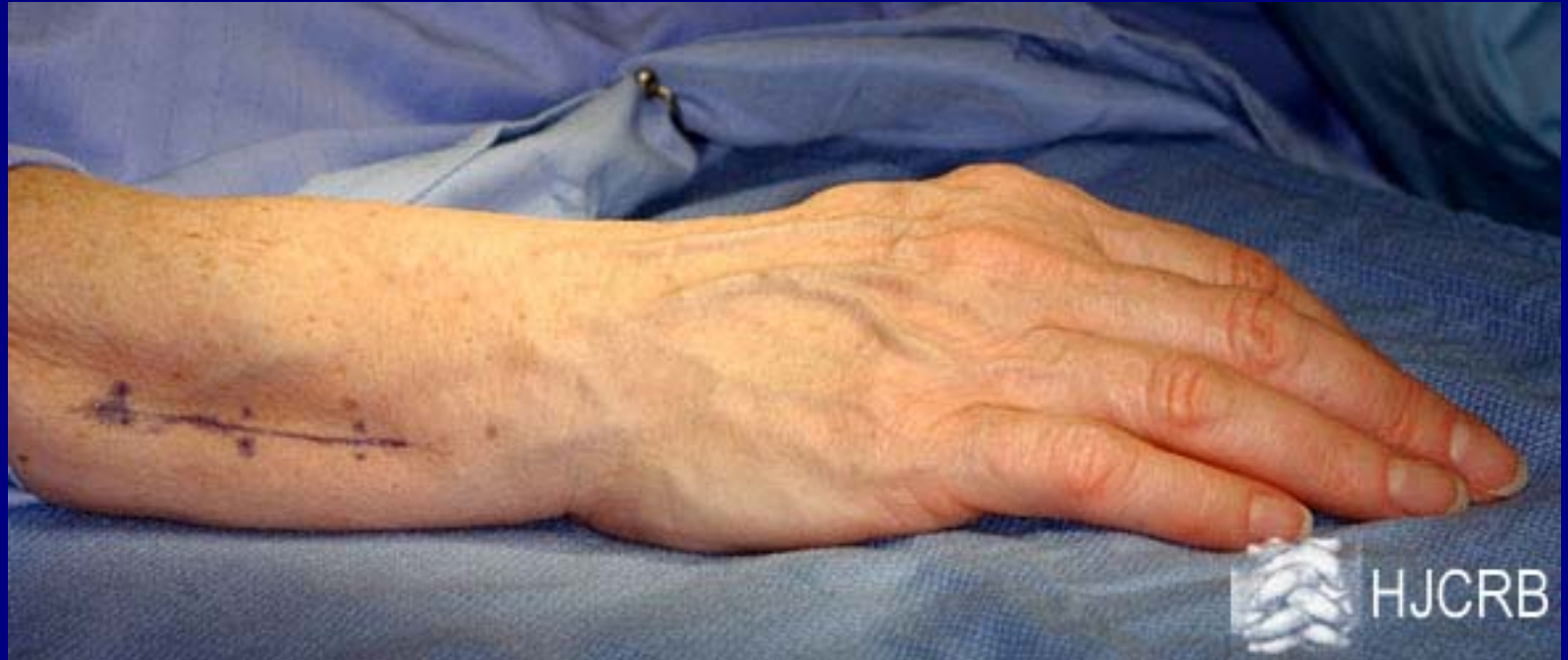

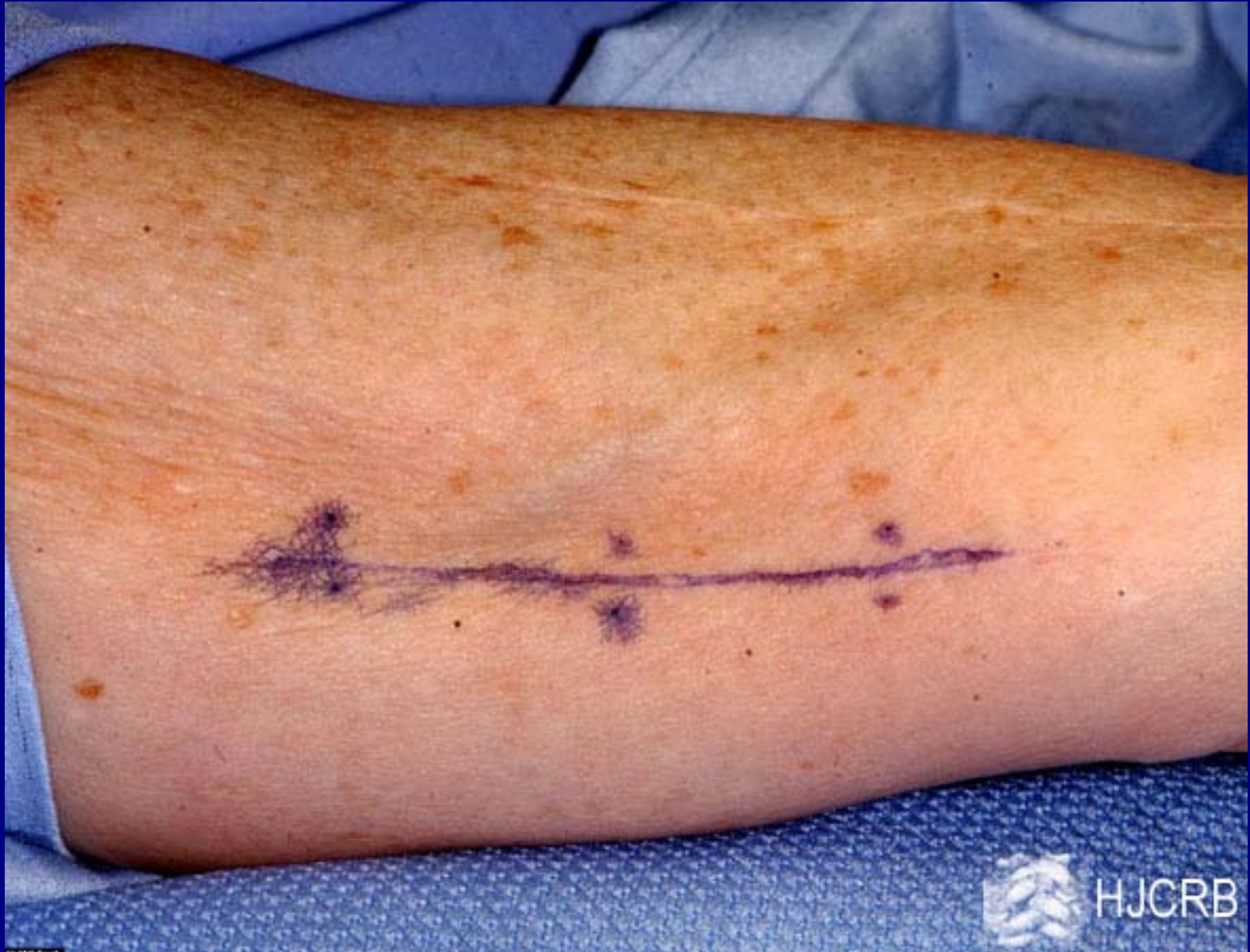

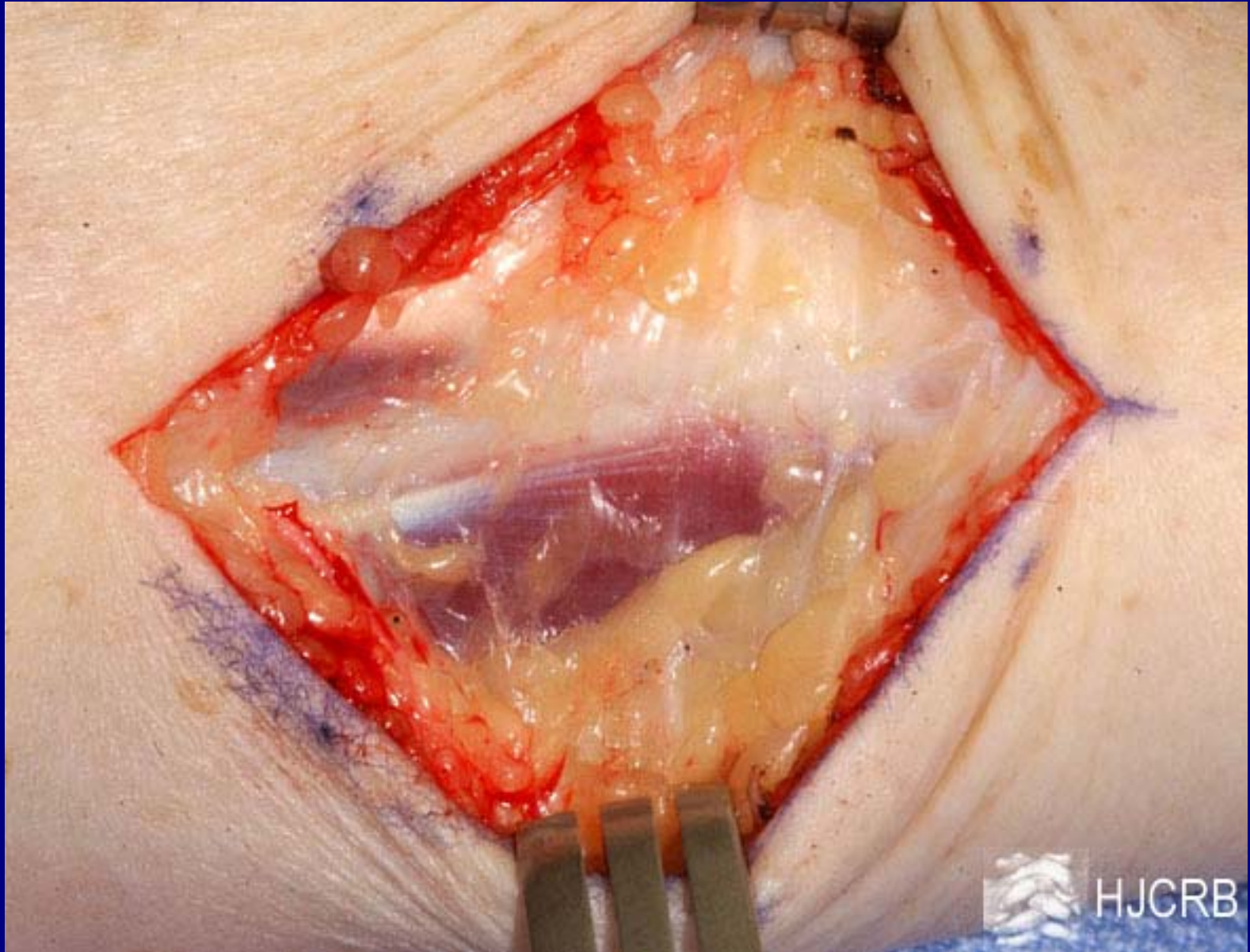

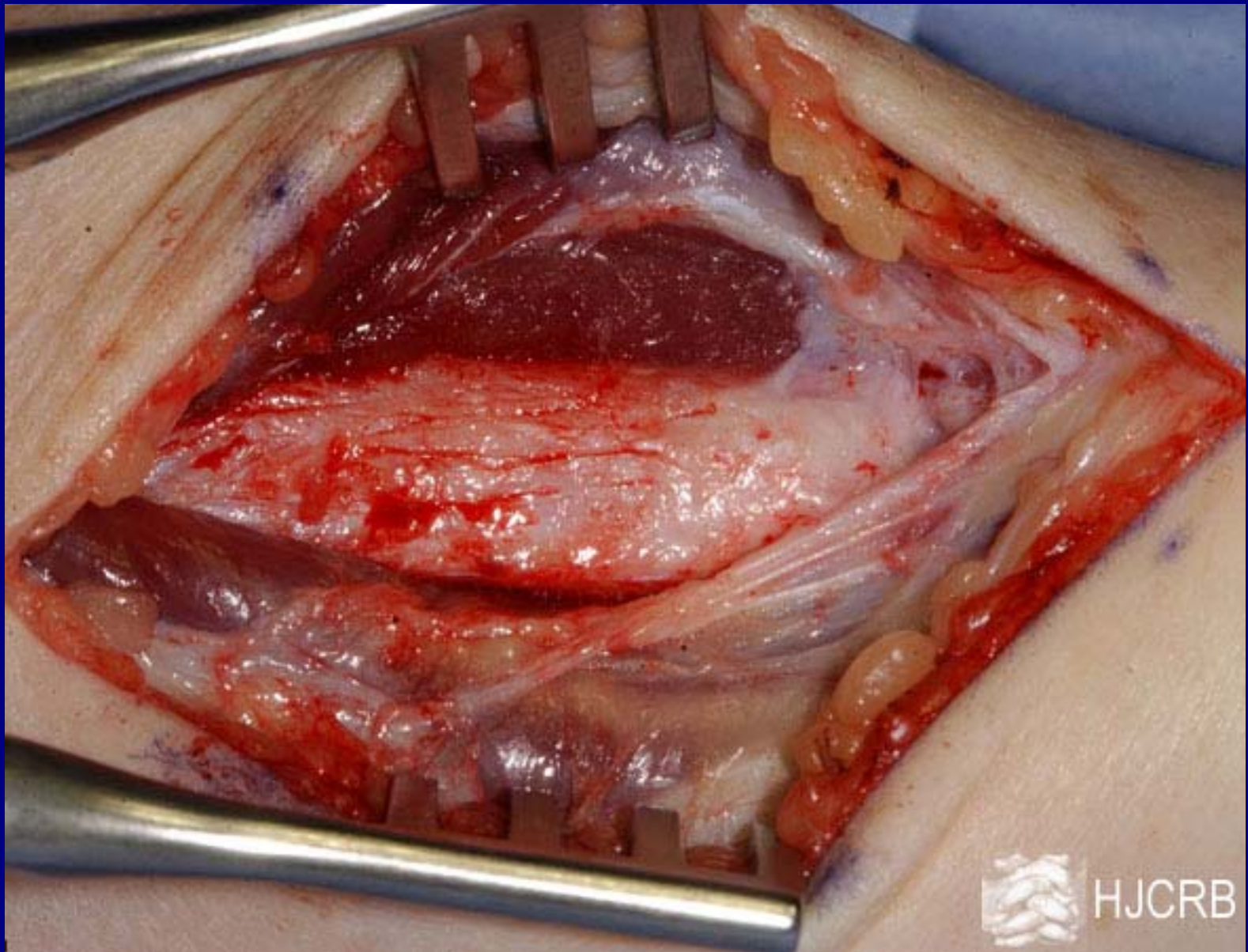

HJCRB

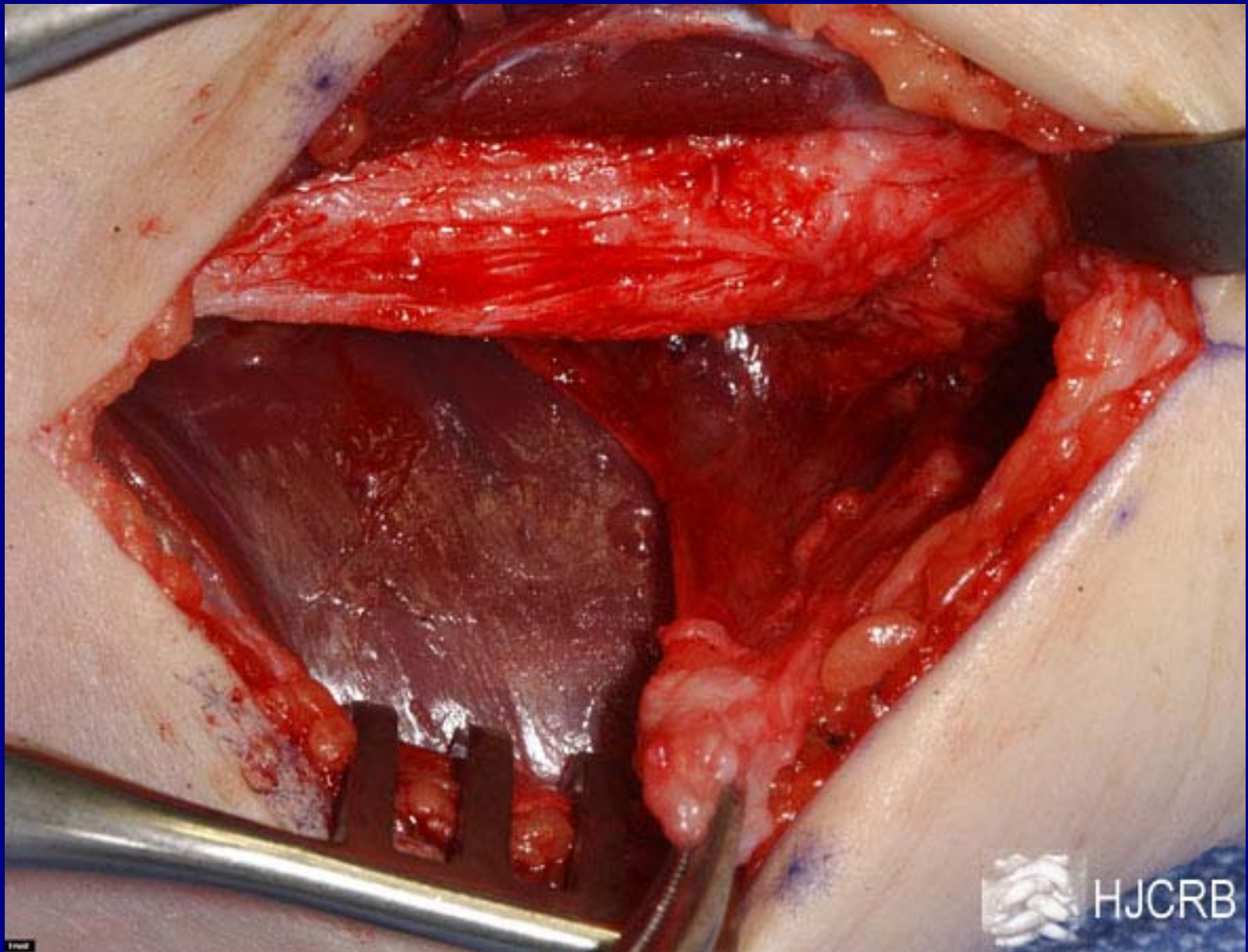

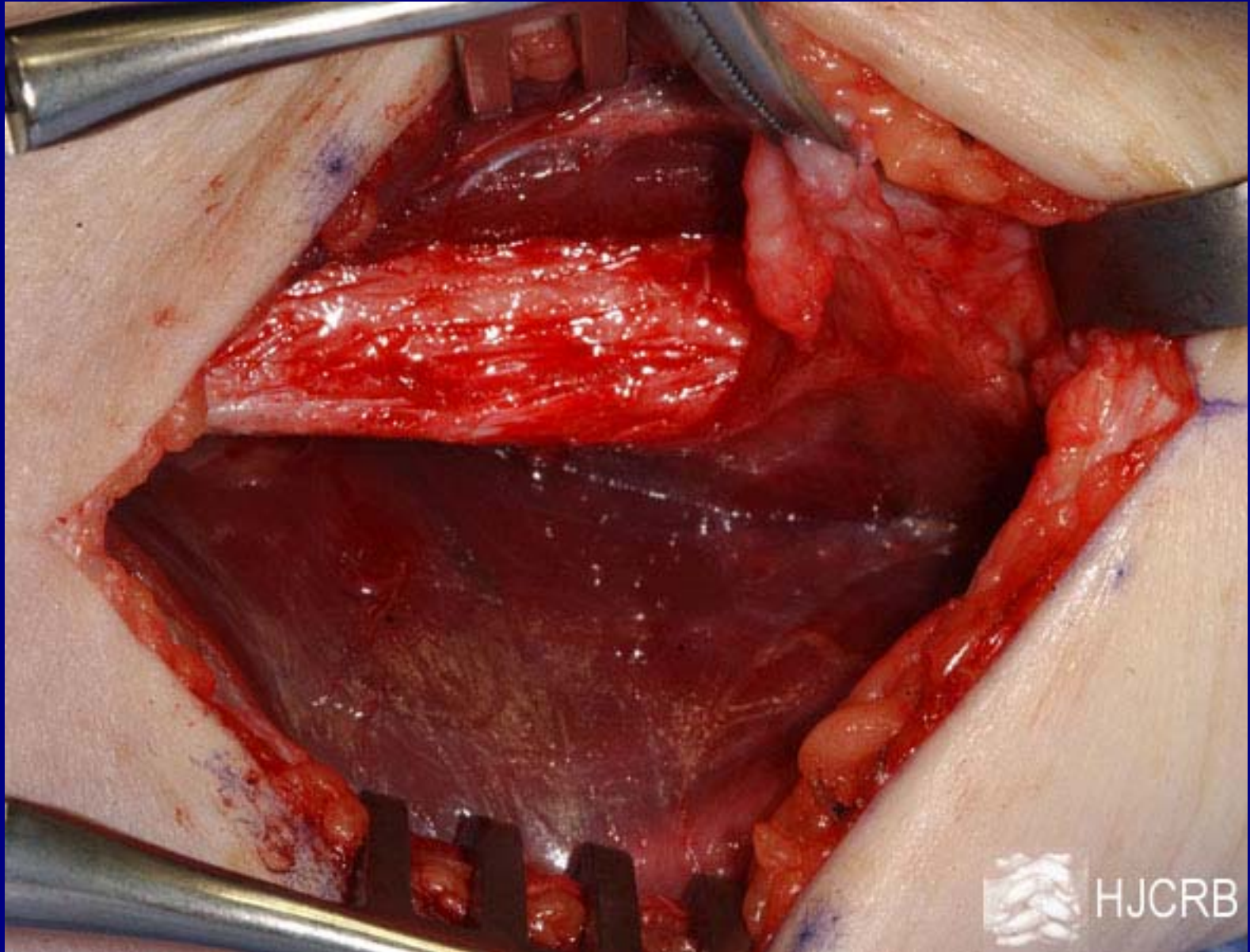

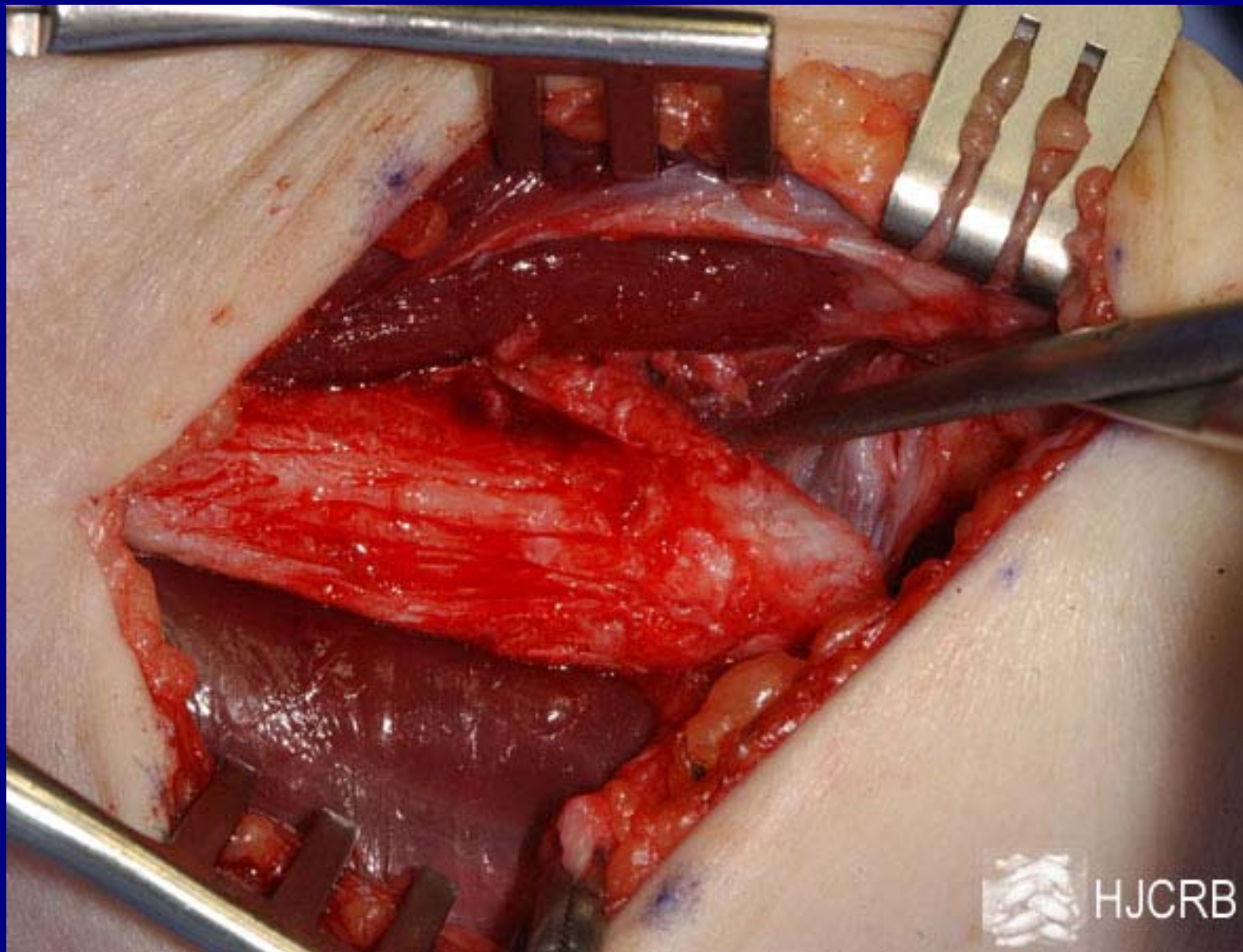

HJCRB

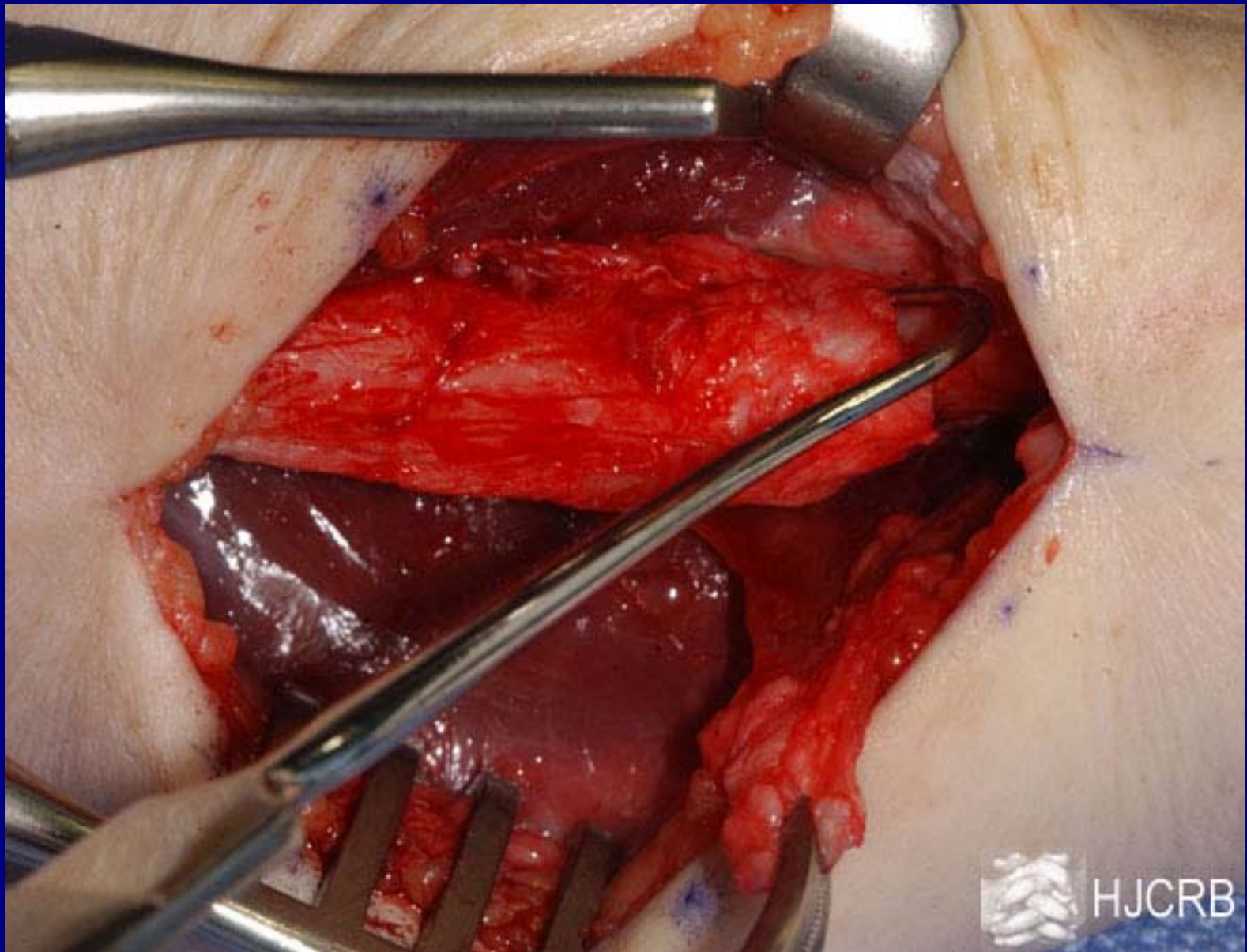

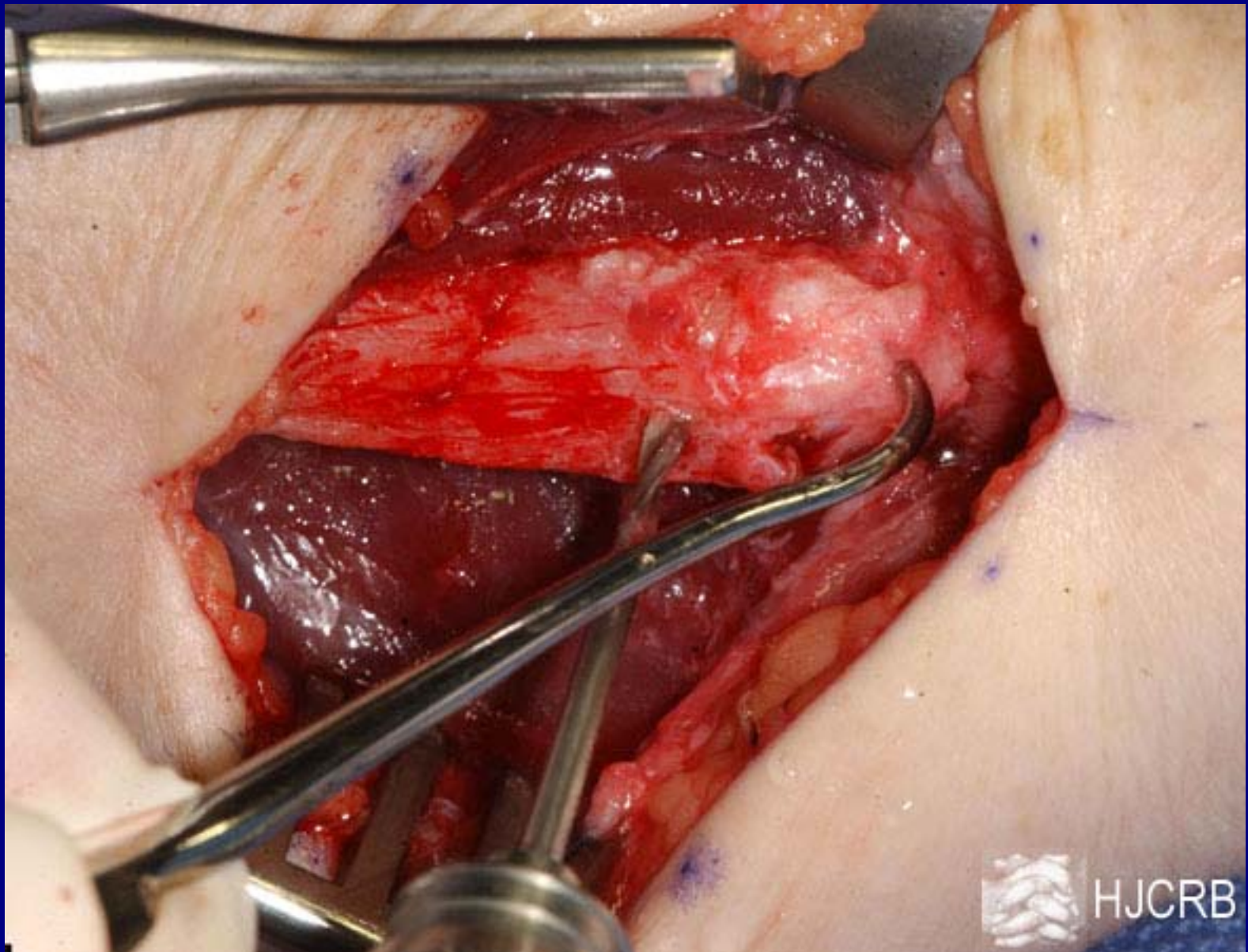

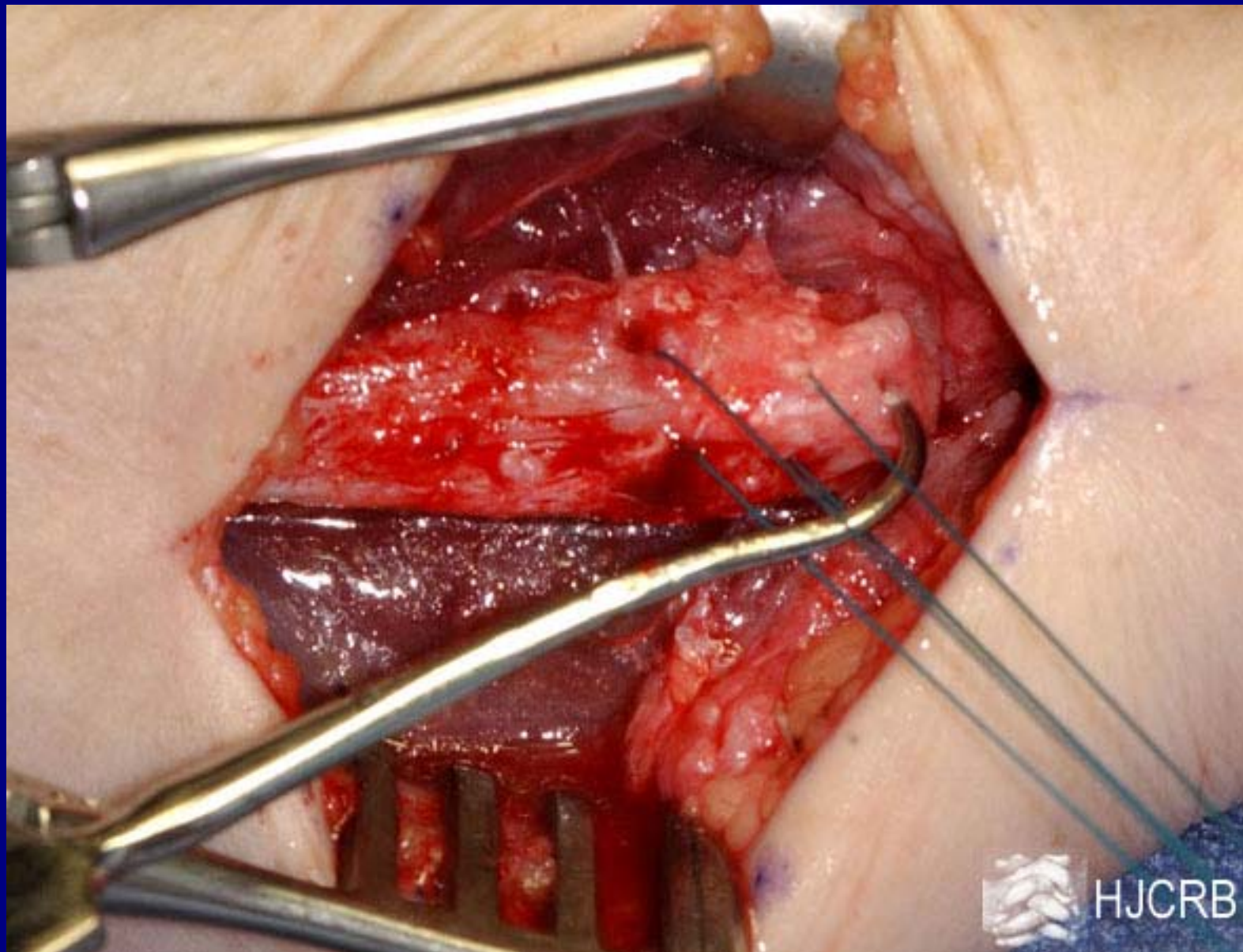

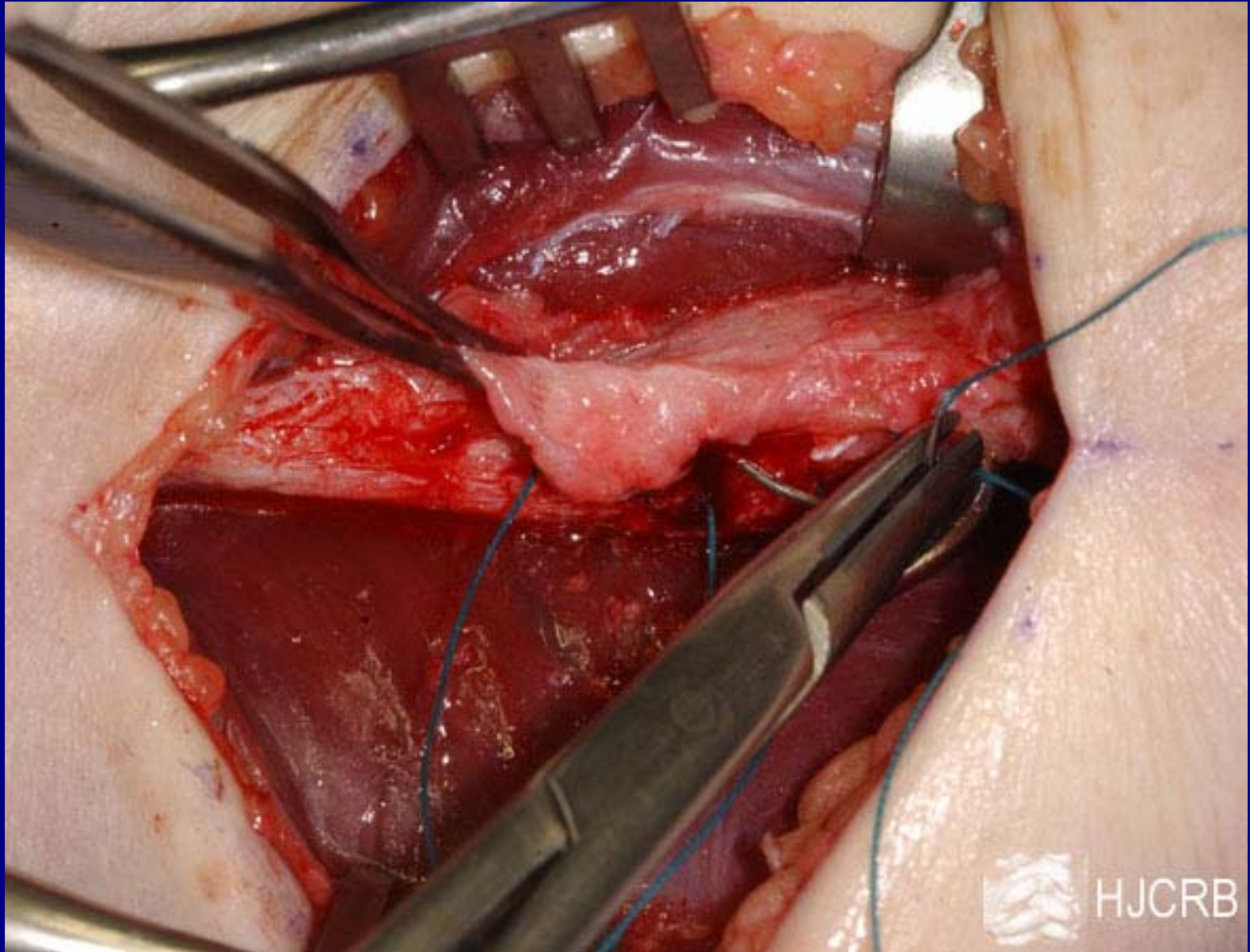

HJCRB





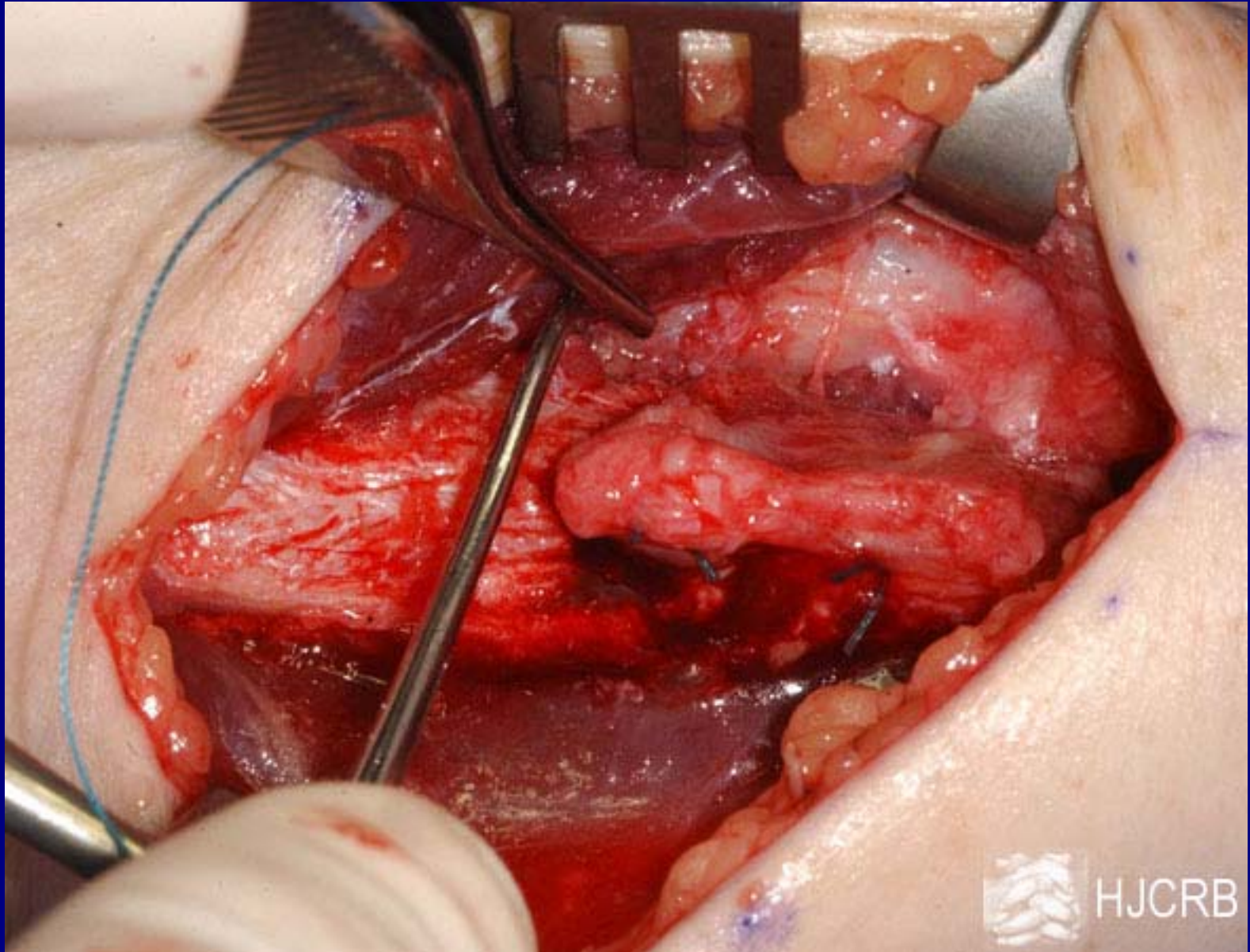

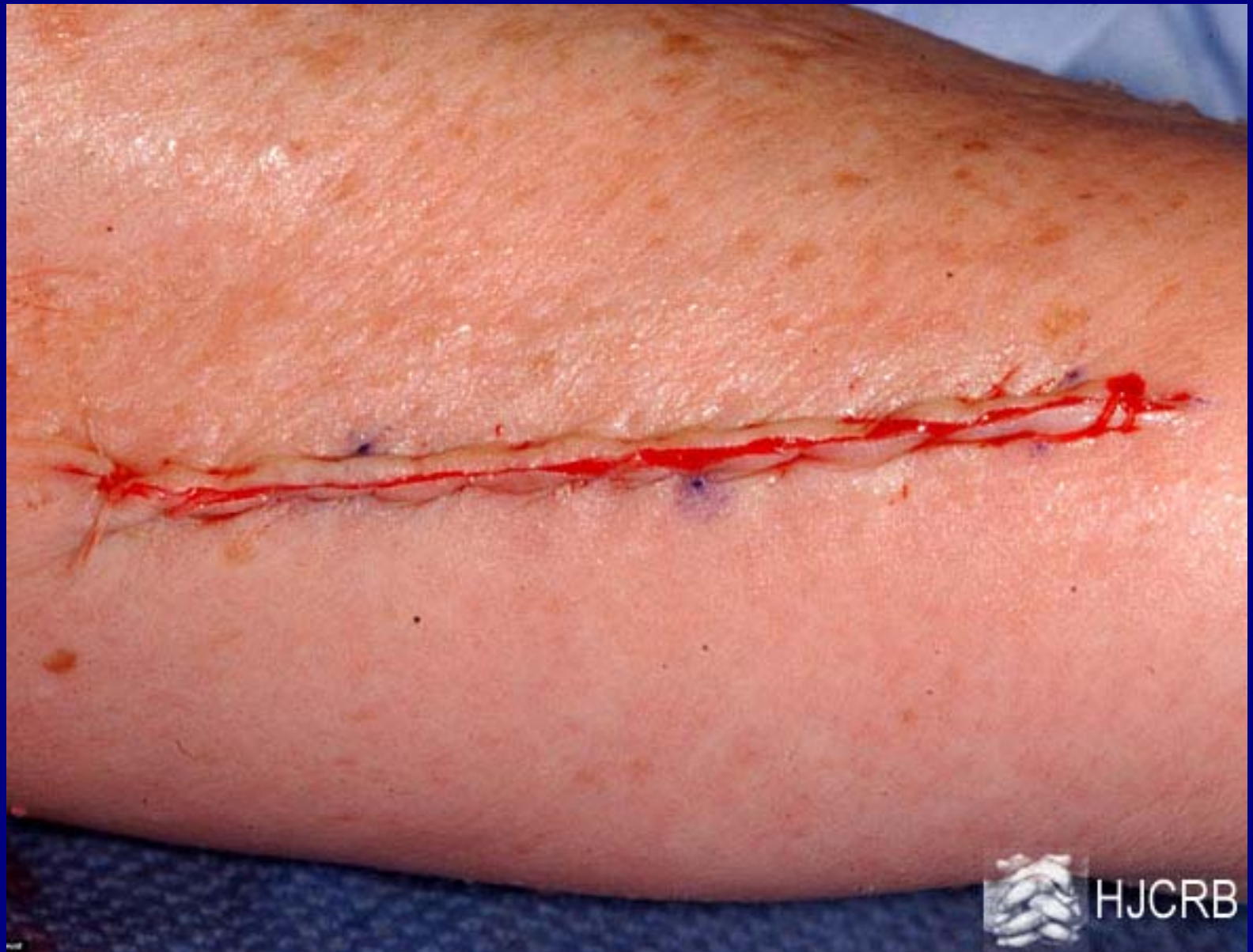

HJCRB





